Examples of diverse morphologies for Pathogenic Spirochetes : Borrelia burgdorferi forms – Alan B. MacDonald M.D.

Compare with Dr. Warthin's Grid of T. Pallidum profiles

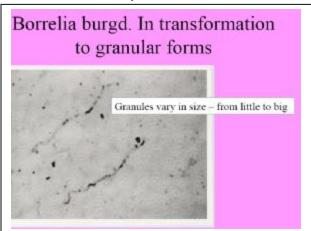

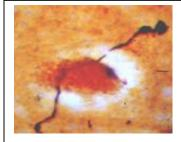

Figure --Borrelia in Sudden Infant Death Autopsy brain



Figure Borrelia burgdorferi B31 reference strain in Aged culture

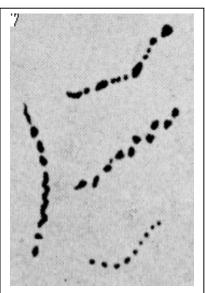

Figure -- Treponema Pallidum emerging dot-like granular forms



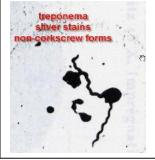

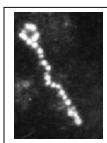

Figure --H5532 Monoclonal antibody positive - Uniquely specific for outer surface protein OspA of Borrelia burgdorferi

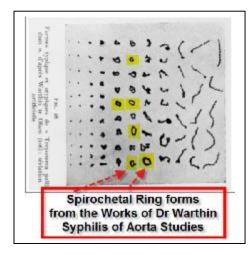

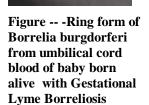

Diverse Spirochetal Morphologies - Alan B. MacDonald, M.D.

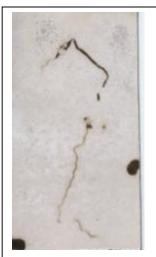

Figure --Aged Culture of Borrelia burgdorferi ATCC B31 strain showing striaghtened spirochetes

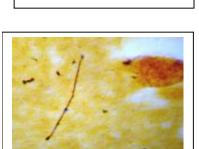

Figure --Sudden Infant Death Autopsy brain - Straightened form (Non coiled) of Borrelia

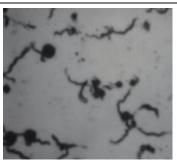

Figure --Borrelia burgdorferi strain B31 in culture - variable corkscrew, straightened, and cystic forms

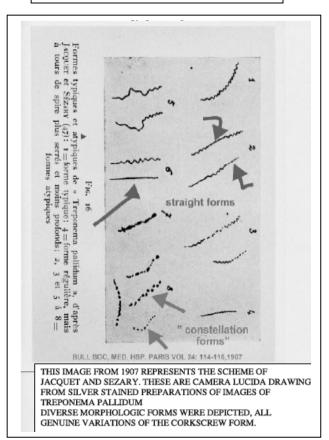

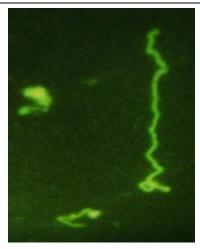

Figure -- Borrelia spirochetes stained with Barbour monoclonal H9742 - Borrelia Flagellin specific -Fetal death in utero

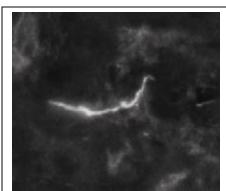

Figure --Borrelia in Hamster Autopsy tissue- Experimental infection - H5332 MAB for OspA protein

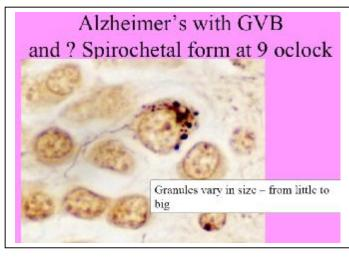

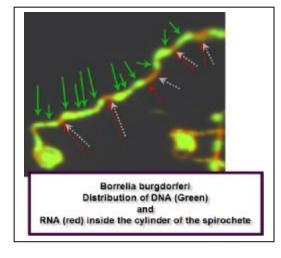

Diverse Spirochetal Morphologies - Alan B. MacDonald, M.D.

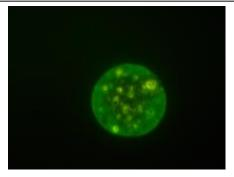

Figure --Cystic form of Borrelia burgdorferi grown in culture from spinal fluid after 16 months of incubation in patient with positive Western Blots in Spinal Fluid and Serum

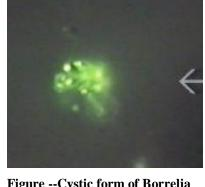

Figure -- Cystic form of Borrelia burgdorferi from Alzheimer Disease fresh brain imprint -Stained with H9724 Monoclonal antibody

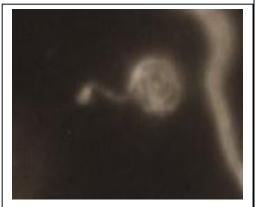

Figure --Evolution of Cystic borrelia from culture of Reference strain of Borrelia burgdorferi strain B31

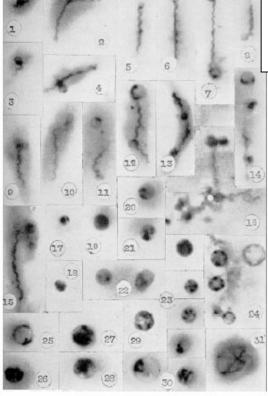

Figure 18 Moutage of Cystic spirochetal forms derived from *Treponemal* spirochetes, from Dr Edward Delamater and colleagues, 1950

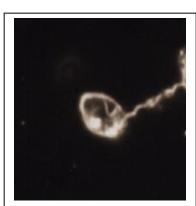

Figure --Cystic spirochetal from emerging from B31 stain of Borrelia burgdorferi in culture

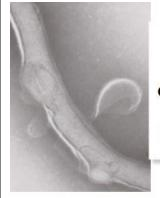

Cyst forms emerging from cylinder

Borrelia Burgdorferi b31 Reference Strain

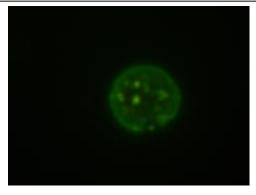

Figure -- Cystic Borrelia burgdorferi cultured from Spinal Fluid - Patient with Positive Lyme Western blot in Spinal fluid with Intrathecal anttibody production